

Fig. 1

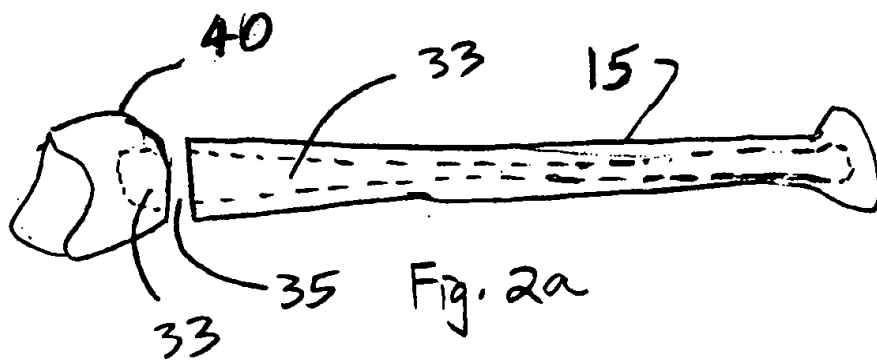

Fig. 2a

GENERIC FRACTURE CLASSIFICATION

DISTAL RADIUS

Type

(LAT) PATTERN (PA VIEW)

A
EXTRA ARTICULAR



Fig. 2b

B
MARGINAL

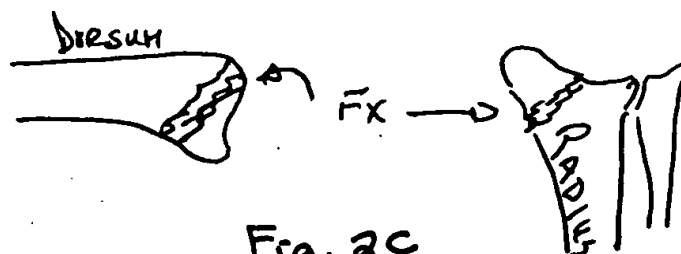

Fig. 2c

C
INTRA ARTICULAR

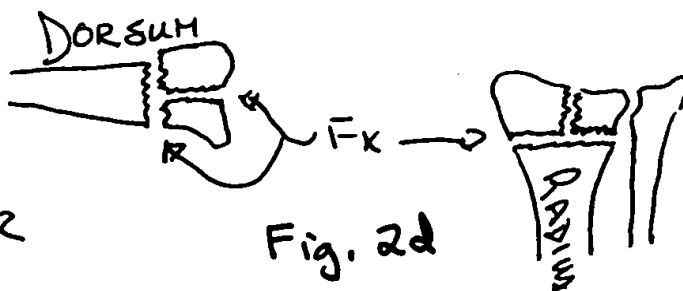

Fig. 2d

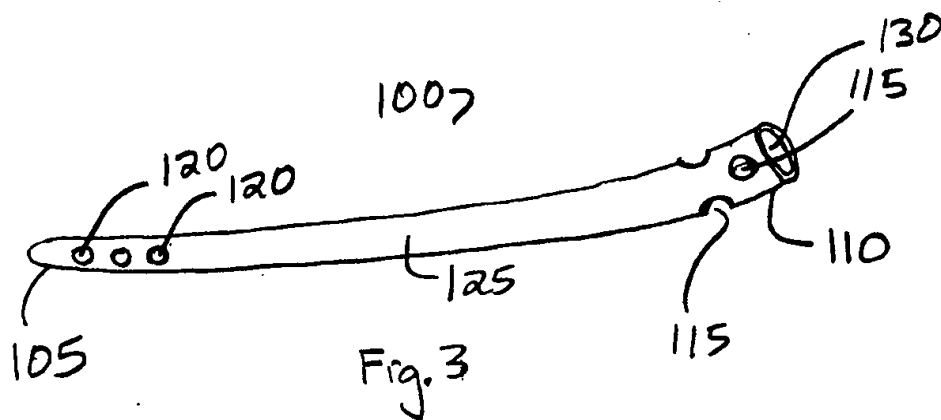

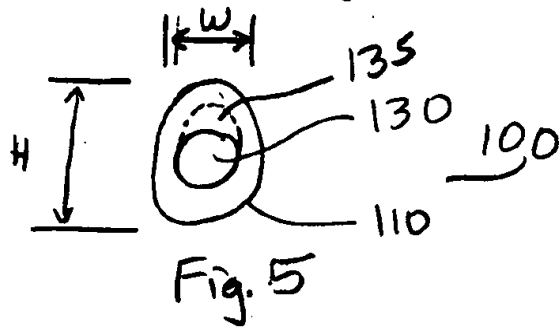

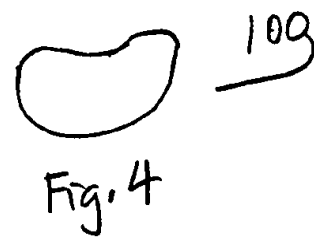

Fig. 6

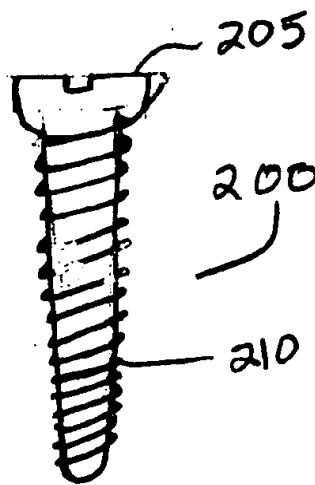

Fig. 8



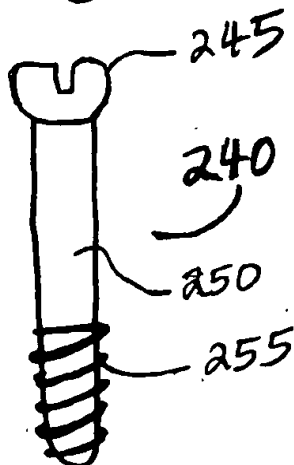

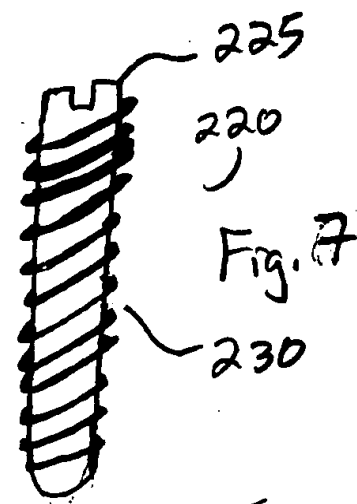

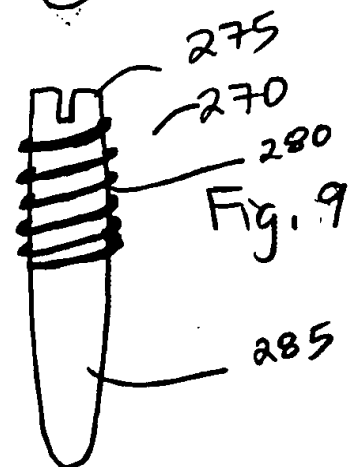

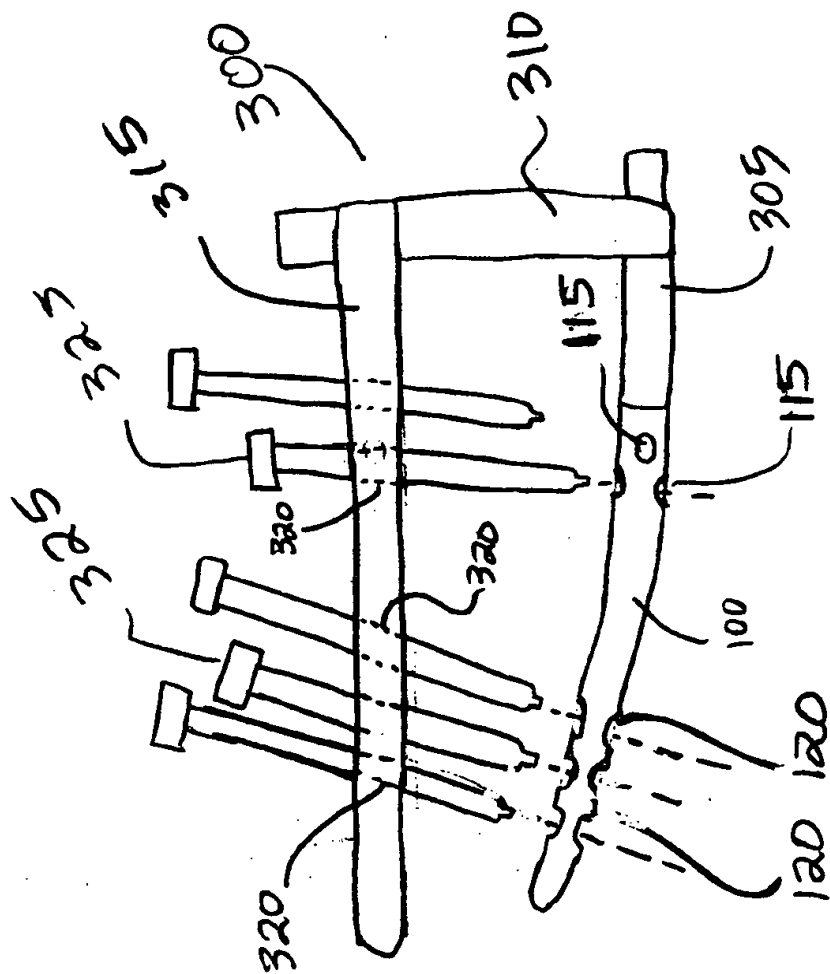

Fig. 10



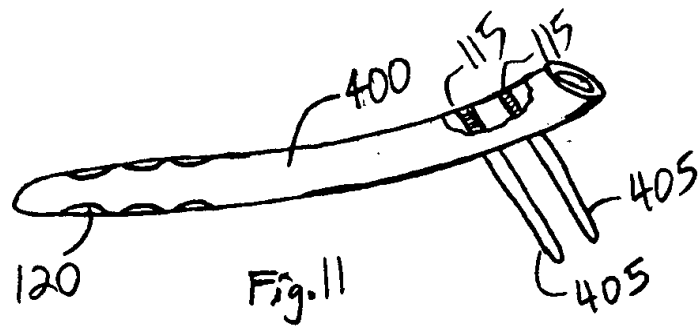

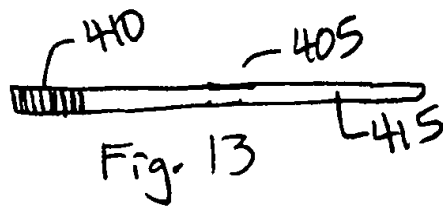

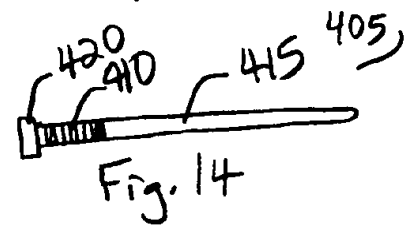

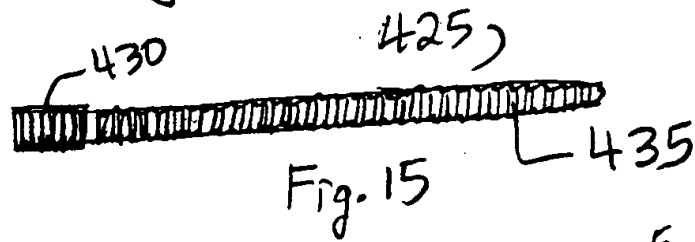

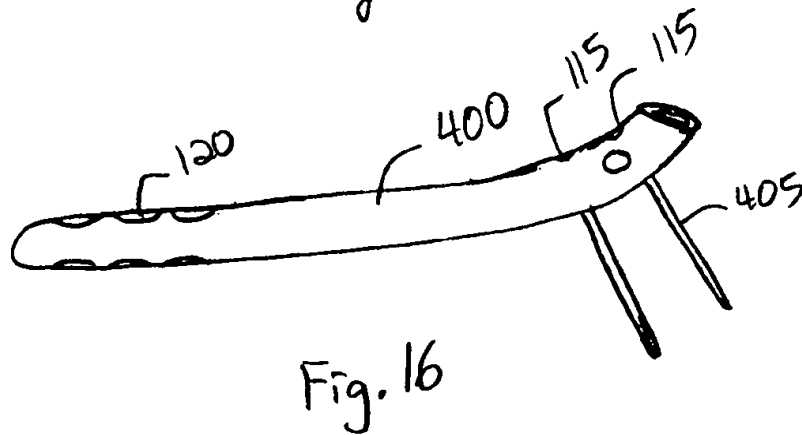

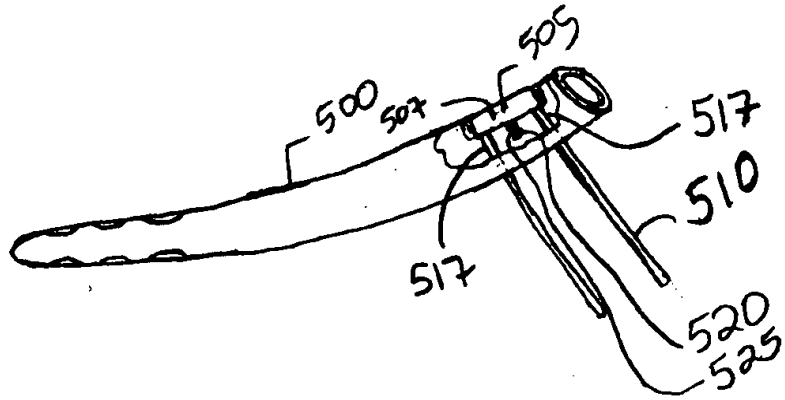

Fig. 17

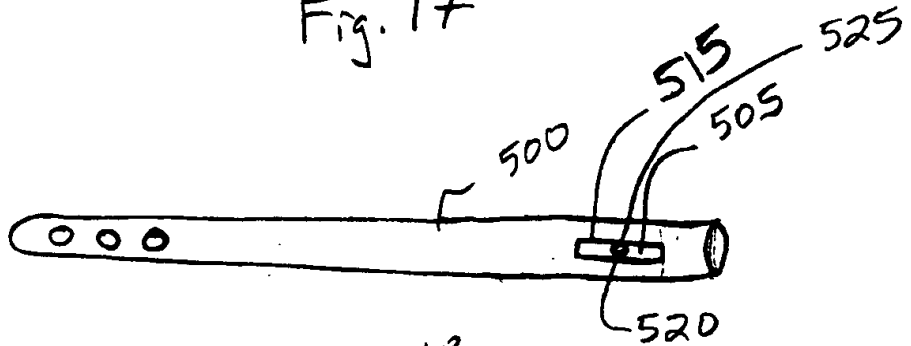

Fig. 18

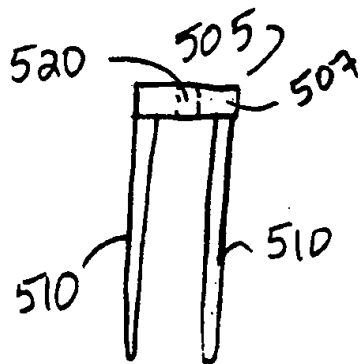

Fig. 19

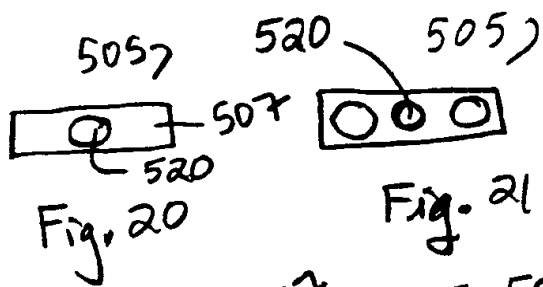

Fig. 20

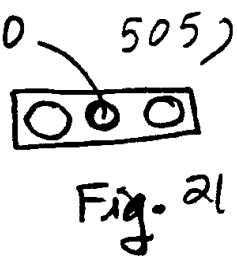

Fig. 21

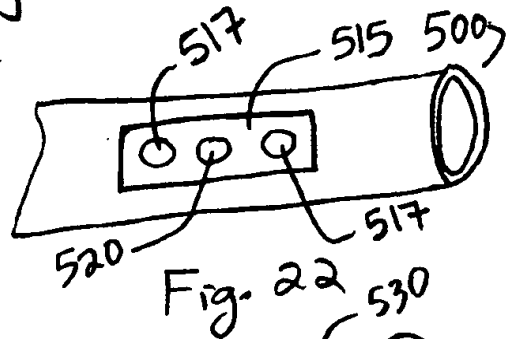

Fig. 22

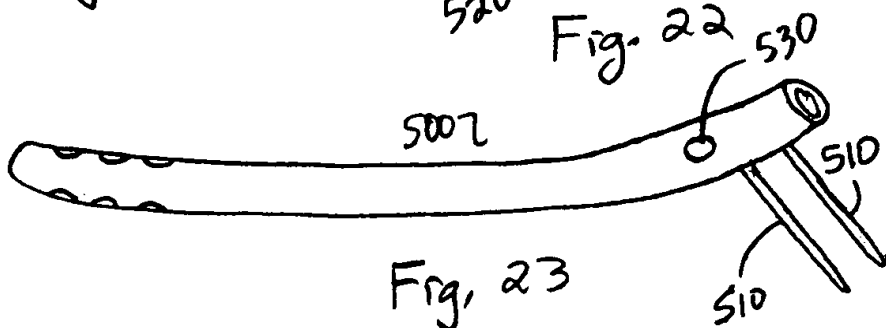

Fig. 23

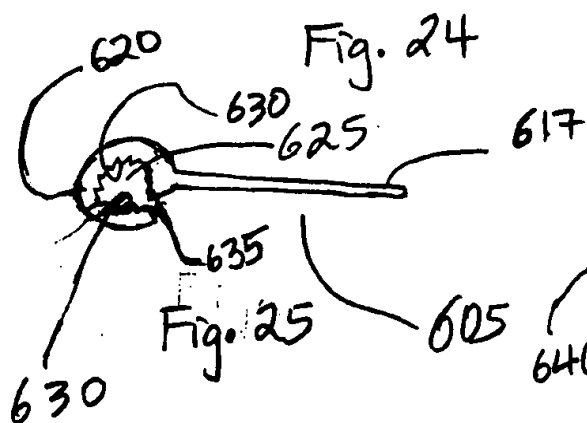

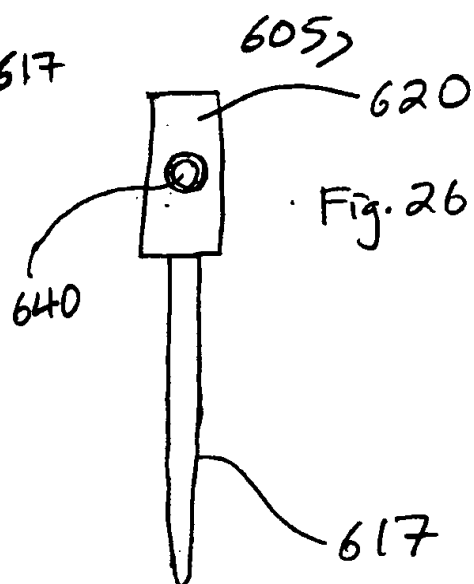

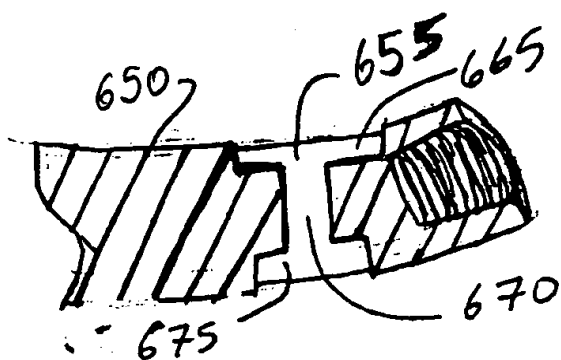

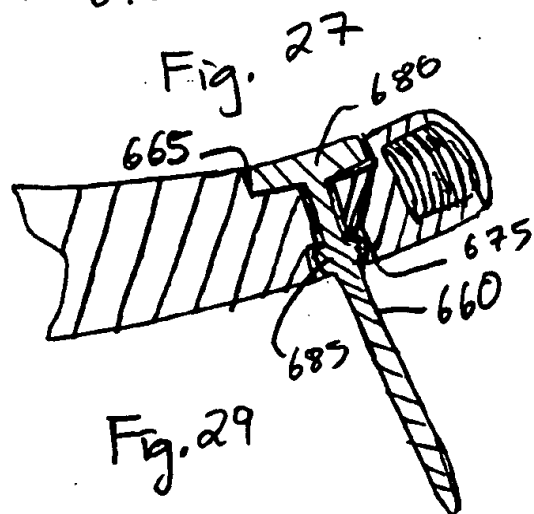

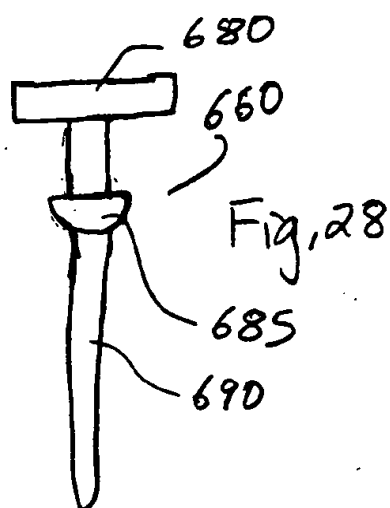

FIG. 30



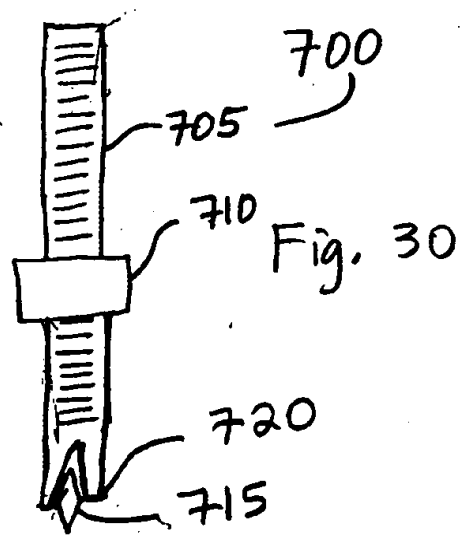

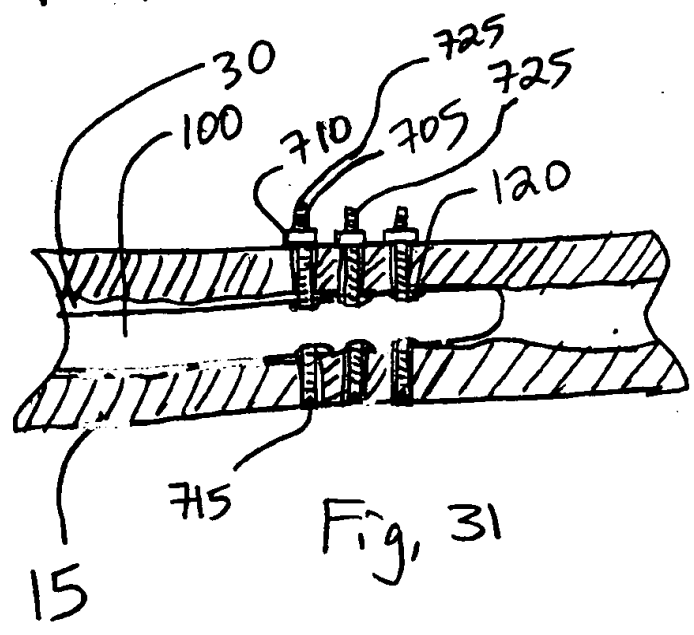

102F07: 41552660



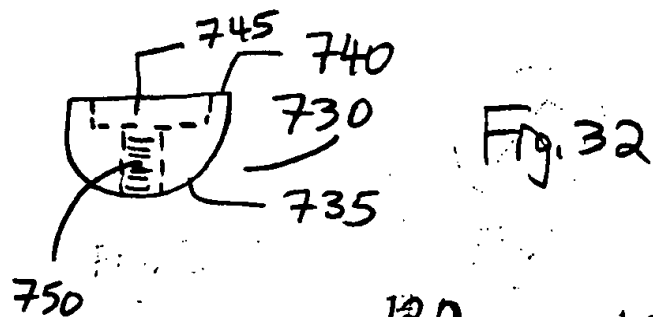

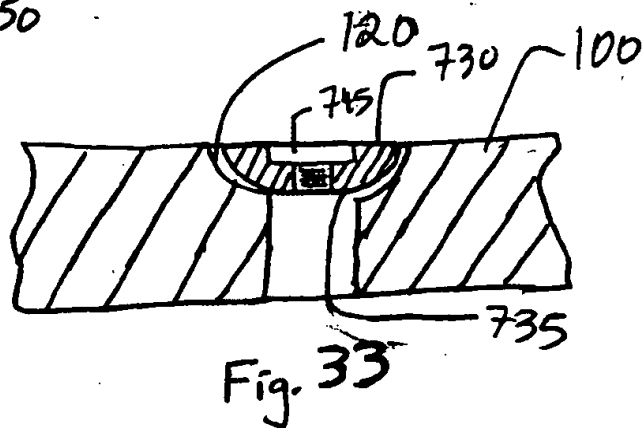

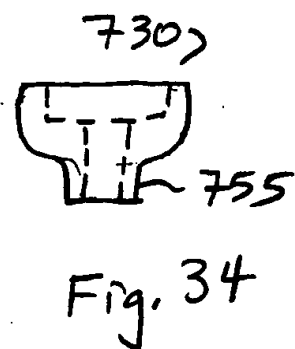

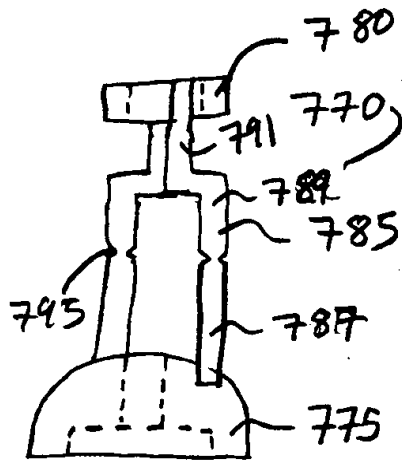

Fig. 35

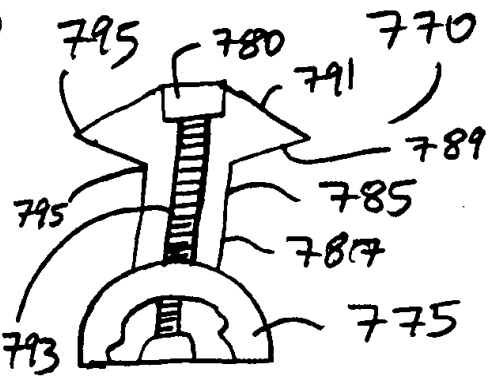

Fig. 36

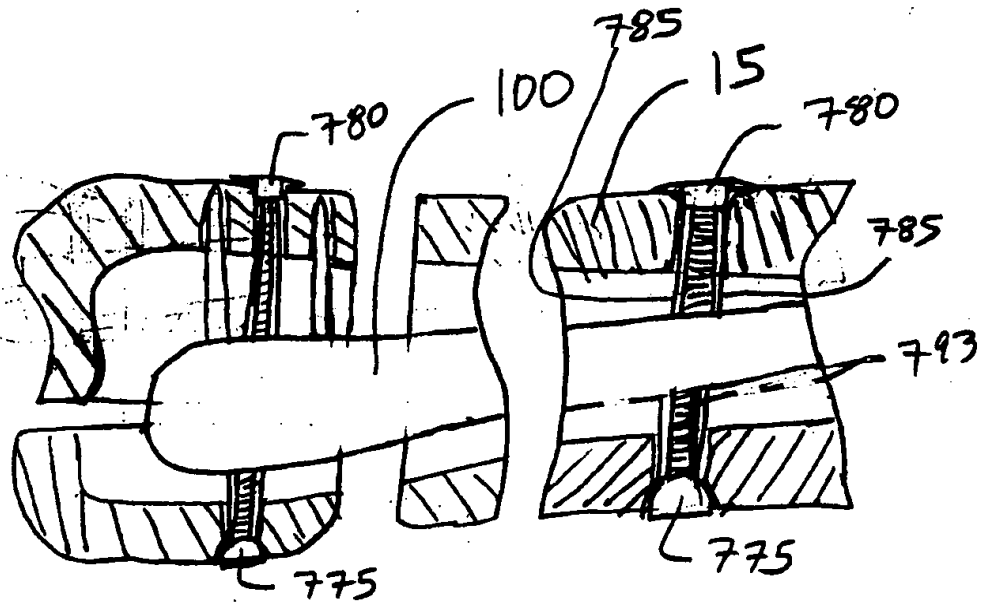

Fig. 37

